

Unexpected intracranial location of a *Cephenemyia stimulator* larva in a roe deer, *Capreolus capreolus*, revealed by computed tomography

Inesperada ubicación intracraneal de una larva de *Cephenemyia stimulator* en un corzo, *Capreolus capreolus*, detectada mediante tomografía computerizada

Luis E. Fidalgo¹, Ana M. López-Beceiro¹, Carlos Martínez-Carrasco², Noelia Caparrós-Fontarosa³, Antonio Sánchez³, Mónica Vila¹, Daniel Barreiro¹, Mathieu Sarasa⁴ & Jesús M. Pérez^{5,6*}

1. Departamento de Ciencias Clínicas Veterinarias, Universidad de Santiago de Compostela, Avda. Carballo Calero s.n., 22741 Lugo, Spain.
2. Departamento de Sanidad Animal, Campus de Excelencia Internacional Regional "Campus Mare Nostrum", Universidad de Murcia, Campus Espinardo, 30100 Murcia, Spain.
3. Departamento de Biología Experimental, Universidad de Jaén, Campus Las Lagunillas s.n., 23071 Jaén, Spain.
4. BEOPS, 1 Esplanade Compans Caffarelli, 31000 Toulouse, France.
5. Departamento de Biología Animal, Biología Vegetal y Ecología, Universidad de Jaén, Campus Las Lagunillas s.n., 23071 Jaén, Spain.
6. Wildlife Ecology & Health group (WE&H).

*Corresponding author: jperez@ujaen.es

Abstract

In this study we describe the finding of a *Cephenemyia stimulator* larva in the brain of a roe deer (*Capreolus capreolus*) after performing a computed tomography (CT) scan of its head. Despite this anatomical location of oestrid larvae could be relatively frequent in other genera, such as *Oestrus*, to our knowledge, this is the first reported case involving the genus *Cephenemyia*. Concretely, a second-instar *C. stimulator* larva was found in the basis of the cranium. The location of a macroscopic hemorrhagic lesion involving the brain parenchyma peripheral to the location of the larva suggests that tissue colonization occurred before the animal was hunted. Since no detectable alterations or damage to the cranial bones were observed, we suggest a possible larval migration route drilling the skull bones. Finally, we propose the use of the term "neuromyiasis" to be referred to the invasion of the central nervous system by dipteran larvae, particularly oestrids.

Keywords: *Cephenemyia stimulator*, cerebral myiasis, computed tomography, neuromyiasis, roe deer

Resumen

En este estudio describimos el hallazgo de una larva de *Cephenemyia stimulator* en el cerebro de un corzo (*Capreolus capreolus*) tras realizar una tomografía computerizada (TC) de su cabeza. Aunque esta localización anatómica de larvas de Oéstridos puede ser relativamente frecuente en otros géneros, como *Oestrus*, que sepamos, este es el primer caso que involucra al género *Cephenemyia*. Concretamente, una larva de segundo estadio de *C. stimulator* se encontró en la base del cráneo. La localización de una lesión macroscópica hemorrágica que afectaba al parénquima cerebral periférico a la ubicación de la larva sugiere que la colonización del tejido se produjo antes de que el animal fuese abatido. Dado que no se detectaron alteraciones o daños en los huesos craneales, sugerimos una posible ruta de migración larvaria a través de perforaciones de los huesos del cráneo. Finalmente, proponemos el uso del término "neuromiasis" para referirnos a la invasión del sistema nervioso central del hospedador por larvas de dípteros, particularmente de Oéstridos.

Palabras clave: *Cephenemyia stimulator*, corzo, miasis cerebral, neuromiasis, tomografía computerizada

Introduction

Cephenemyia stimulator (Clark, 1815) causes naso-pharyngeal myiasis in roe deer, *Capreolus capreolus* (Linnaeus, 1758), throughout the Palaearctic (Colwell *et al.* 2006). This oestrid species has unusually been found infesting red deer, *Cervus elaphus* Linnaeus, 1758 (Király & Egri 2004) and an uncommon infection by the moose throat bot fly, *C. ulrichii*, in a roe deer has also been reported in Finland (Nilssen *et al.* 2008). *Cephenemyia stimulator* larvae usually develop closely each other within a single or various pouches in the naso-olfactive area and, with certain frequency, in the oesophagous and respiratory organs of the host, such as trachea and lungs (bronchioles) (Dudzinski 1970, Bernard & Biesemans 1975). *C. stimulator* larvae have also been found in the eustachian tube, in the arytenoid cavity and near the hypophysis of a parasitized roe deer (Ullrich 1938) and might occasionally be swallowed and pass through the digestive tract of the host (Blickle 1956).

Larval migratory routes of first-instar *Hypoderma* spp. larvae include mainly connective tissues and nerves (Colwell 2006). An intracranial myiasis in a horse caused by a first-instar *Hypoderma bovis* (Linnaeus 1758) larva was associated with incoordination of gait, circling to the left, head tilt to the right, partial paralysis of the face, impaired vision and, after necropsy, with haemorrhage and oedema in the brain tissue close to the larva (Hadlow *et al.* 1977).

Aberrant migration of *Cuterebra* larvae into the central nervous system of cats and dogs were also described (Cook *et al.* 1985, Sartin *et al.* 1986, Glass *et al.* 1998). Histopathological findings included presence of parasitic track lesions, superficial laminar cerebrocortical necrosis, cerebral infarction, subependymal rarefaction and astrogliosis and subpial astrogliosis. These features were related to the feline ischemic encephalopathy (Glass *et al.* 1998).

With regards to human hosts, several fatal cases of cerebral myiasis caused by the warble fly, *Dermatobia hominis* (Linnaeus Jr. In Pallas, 1781), were described (Dunn 1934, Rossi & Zucoloto 1973). Such cases involved young patients (children aging less than 2 years) and *Dermatobia* larvae, which commonly cause cutaneous myiasis in humans, entered the cerebral cavity through the bregmatic fontanelle. One case of intracerebral myiasis due to a *Hypoderma bovis* larva was diagnosed in an 8 yr-

old child after detecting the hematoma produced by the larva by means of computed tomography (Kalelioglu *et al.* 1989).

In Europe, *Cephenemyia stimulator* was described in the early XIXth century and its veterinary importance is known since the first half of the XXth (Ullrich 1938, Zumpt 1965, Dudzinski 1970). It has been reported from Austria (Kutzer 2000), the Czech Republic (Salaba *et al.* 2013), Estonia (Jögisalu 2010), Fennoscandia (Norway, Sweden, Finland and Denmark) (Stéen *et al.* 1998), France (Maes & Bullard 2001), Germany (Nickel *et al.* 1986), Hungary (Sugár 1974), Italy (Rivosecchi *et al.* 1978) and Poland (Drozd 1961).

The first cite of *C. stimulator* in Spain comes from Ciudad Real and is recent (Notario & Castresana 2001). In northwestern Spain, this parasite was found by the first time in 2005 (Arias *et al.* 2016). In 2011 and 2012 it was reported parasitizing roe deer in Cataluña (de la Fuente 2014) and Extremadura (Calero-Bernal & Habela 2013), respectively. This oestrid has also been collected from roe deers from Cantabria and País Vasco (Arias *et al.* 2014). In Galicia, Asturias and León, seropositive animals were detected since 2007 and the seroprevalence for the period 2007-2014 reached 38% (Arias *et al.* 2016). In an epidemiological survey on cephenemyiosis in roe deer in Galicia, based on direct diagnosis, prevalence was slightly lower: 31% (López-Beceiro *et al.* 2015). Within this context, the computed tomography (CT), as a no-invasive technique, was adapted to detect *Cephenemyia* larvae within intact (not necropsied) roe deer heads (Fidalgo *et al.* 2015).

This work describes a case with an unusual location of a *Cephenemyia stimulator* larva in the brain of a roe deer, which was first detected with the aid of the CT.

Materials and methods

Material used in this study was the head of an adult male roe deer, *Capreolus capreolus*, (4 yr-old), which was selectively hunted (trophy) in 27th June 2012 in Santa Colomba de Somoza Council (León province, northwestern Spain). This animal was repeatedly observed during the two previous months. When shot, the animal was in good condition and showed no signs of abnormal behaviour and/or locomotion. The head was removed, introduced in

a plastic bag and kept at 4°C in a refrigerator until CT analysis.

Twenty hours after being harvested, the head of this roe deer was analyzed with an ECLOS 16™ system (Hitachi Medical Systems, Inc., Tokyo, Japan) with acquisition parameters of 120 kVp, 150 mA and 1 s per rotation. Scans of the deer head were obtained in sections of 1.25 mm and 0.63 mm in thickness, using soft tissue and bone filters, respectively (Fidalgo *et al.* 2015).

After CT analysis, the head was cut as described by Fidalgo *et al.* (2015) and all anatomical parts were carefully examined looking for oestrid larvae and possible associated lesions. Oestrid larvae found were individually fixed in absolute ethanol. Their morphological identification was carried out following descriptions by Zumpt (1965) and Bernard & Biesemans (1975). Larval DNA was extracted by means of the HotSHOT technique (Truett *et al.* 2000). Two specific primers were used to amplify a 689 bp fragment of the cytochrome c oxidase subunit I (COI) (UEA7: 'TACAGTTGGAATAGACGTTGATAC-3'; UEA10: -TCCAATGCACTAATCTGCCATATTA-3') previously described by Zhang & Hewitt (1997). Amplification products were resolved in 1% agarose gels stained with ethidium bromide, purified with the QIAamp Gel Extraction Kit (Qiagen) and cloned in JM109 bacteria using PGEMT-easy vector (Promega). Finally, two positive clones were sequenced in both directions.

Results and Discussion

The CT revealed the presence of ovoid structures in nasal and ethmoidal turbinates of the right side (Fig. 1A, B). They were well delimited from the surrounding tissues and previous results indicated that they were probably oestrid larvae. CT also detected ovoid structures of soft-tissue and well delimited ovoid structures in the right side of the cranium basis, at the level of the middle fossa, with small radio-transparent foci (Fig. 2A, B). No osteolysis was observed in the nasal turbinates or in the nasal septum, nor mucous thickening or associated rhinitis. No macroscopic alterations of the cranium bones nor the encephalic tissue were detected. After performing necropsy, eight third-instar larvae were found in the nasal passages and a second-instar larvae in the encephalum, concretely at the level of the middle fossa (Fig. 3). Brain parenchyma surrounding this larva presented clear macroscopic hemorrhagic lesions.

The morphology and size of collected larvae fitted the descriptions of *Cephenemyia stimulator* given by Zumpt (1965) and Bernard & Biesemans (1975). Sequences obtained from positive clones (GenBank accession numbers: MG763915 and MG763916) were practically identical each other and reached a 99.4 % of identity with regards to the COI sequence for *C. stimulator* available at the GenBank.

The fact of finding *C. stimulator* larvae of different instars simultaneously in the same host could be explained by the production of several larval generations per year (Dudzinski 1970), by the ability of first-instar larvae to become hypobiotic and overwinter into the host head cavities and/or also by an asynchronous development of each larva (Colwell *et al.* 2006). In our case, only one larva was found associated with macroscopic hemorrhagic lesions of the surrounding brain tissue, but no clinical nervous signs in the animal before being shot and, as could be expected (Rossi & Zucoloto 1973). This ectopic location without apparent signs of disease could be explained by a very recent migration of the larva or even by a *post-mortem* migration. Dudzinski (1970) suggested that, if necropsy is delayed with regards to the host death, then larvae can move within the head cavities and reach a "random" distribution. In our case, the short time elapsed between sample collection and CT analysis, and the fact that during this period it was maintained at 4 °C, make larval movement very unlikely. Histologic variation of lesions caused by *Hypoderma lineatum* suggests that larval migration in the horse brain can last several days (Olander 1967). In fact, we found a "normal" location of the 8 third-instar larvae and an absence of larvae in the proximal section of the trachea and esophagus. On the other hand, the presence of surrounding hemorrhagic lesions is associated with active blood circulation through the vascular system (Brooks 2016).

Moreover, the ability of the larva to reach the cerebral cavity without causing damage to cranial bones is noteworthy, in particular taking into account that it was a second-instar larva, with a relatively large size (> 4 mm in diameter). Possible larval migration routes include the labyrinthus ethmoidalis, through the meatus ethmoidalis to reach the cribosum plate of the ethmoides, which delimitates the nasal and cranial cavities each other. This is a very thin plate containing numerous orifices. After passing this plate, the larva could have followed the sub-dural via to reach its final location.

If so, and even in the case of one or several nervous connections become damaged, few or none host behavioural signs would be expected both at short or medium-long term. Anyway, this hypothesis implies certain ability of the larva to perforate soft tissues.

When possible, the methods commonly used to diagnose cephenemyiasis in roe deer and other hosts, would benefit from being complemented with observational studies of the host behaviour in order to address the frequency of the cases like that described here (which was the only one of 75 scans made). Finally, we want to emphasize that the brain is not usually sampled in necropsies of ungulate

heads for collecting oestrid larvae. Therefore, the use of computerized tomography can become very useful for determining the real frequency of this “aberrant” larval location in this and other hosts, even when still alive.

In conclusion, despite this is the first reported case in which a *Cephenemyia stimulator* larva has been found within the host brain, the occurrence and implications of the invasion of the cranial cavity by larvae of Oestridae species underline the need for a reappraisal of our understanding of host-myiasis interactions. For cases involving the invasion of the central nervous system by dipteran larvae, we propose the use of the term “neuromyiasis”.

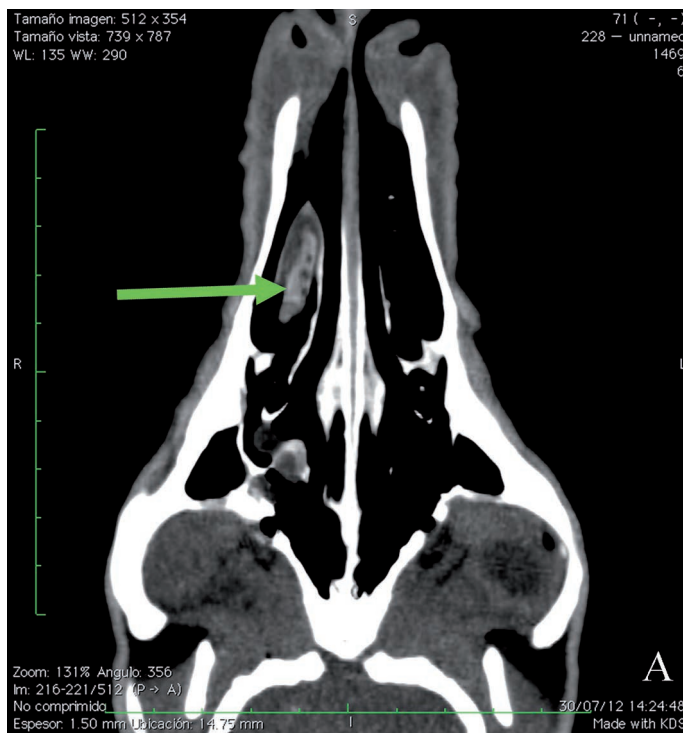

Figure 1. A) Sagittal computed tomography scan of the roe deer head. Arrow points a well-delimited ovoid structure (a third-instar oestrid larva). B) Axial computed tomography. Arrow points well-delimited ovoid structures (third-instar oestrid larvae).



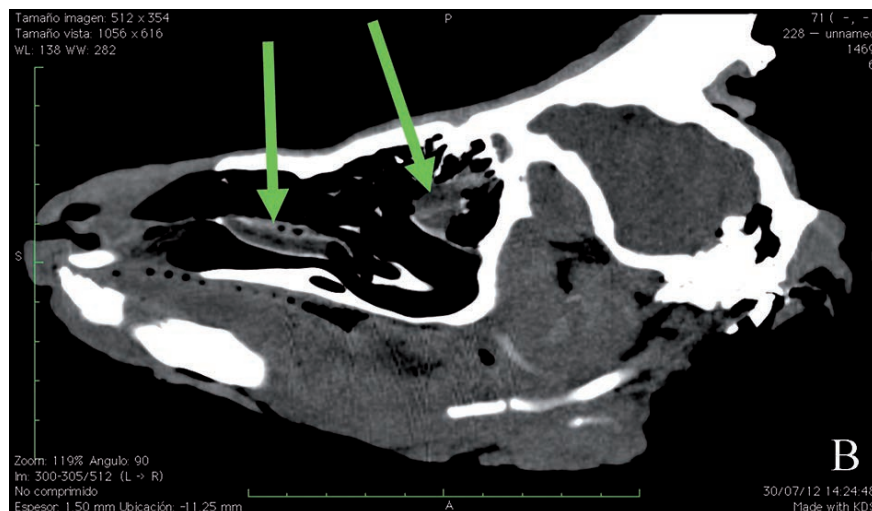

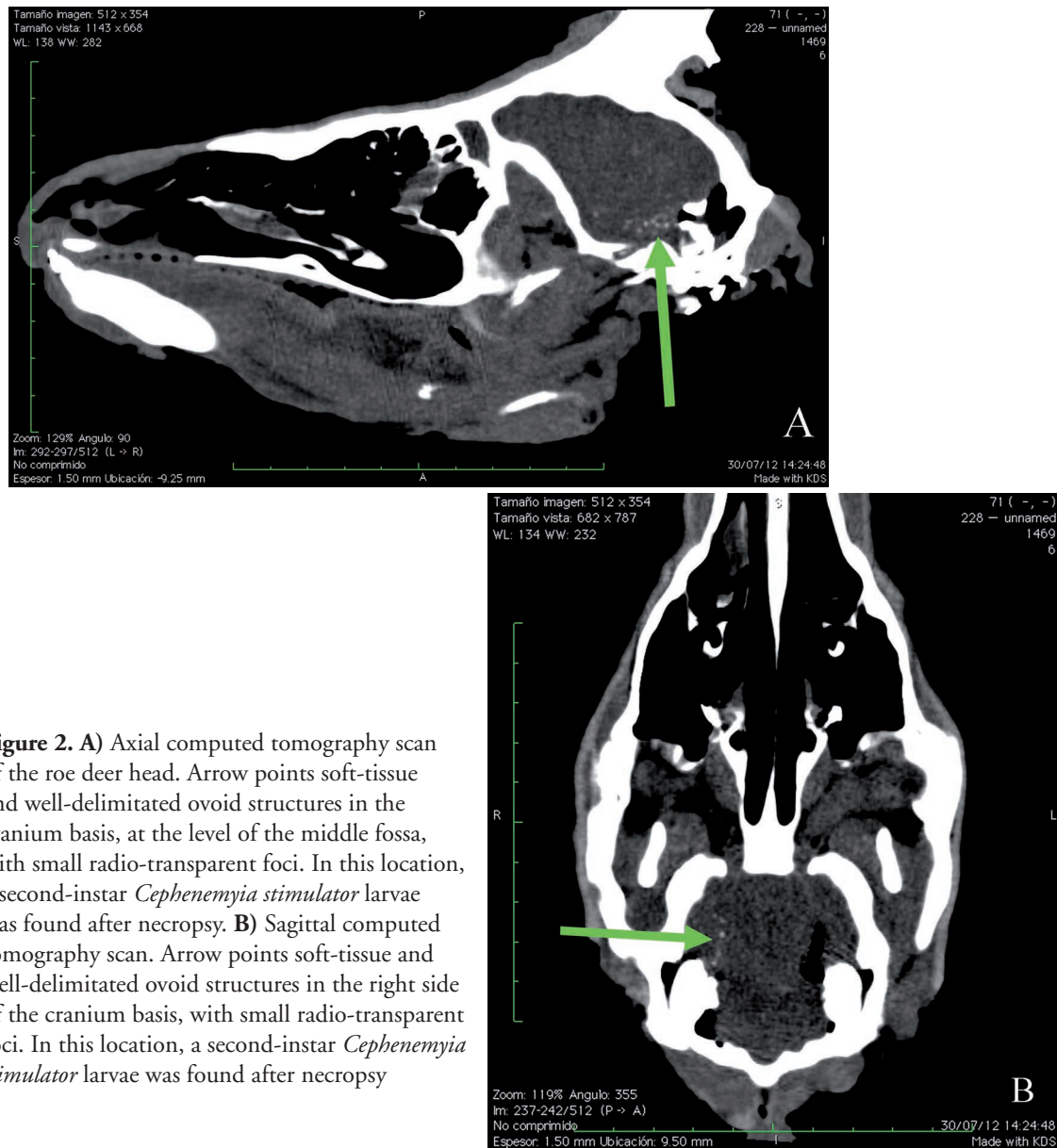

Figure 2. **A)** Axial computed tomography scan of the roe deer head. Arrow points soft-tissue and well-delimited ovoid structures in the cranium basis, at the level of the middle fossa, with small radio-transparent foci. In this location, a second-instar *Cephenemyia stimulator* larvae was found after necropsy. **B)** Sagittal computed tomography scan. Arrow points soft-tissue and well-delimited ovoid structures in the right side of the cranium basis, with small radio-transparent foci. In this location, a second-instar *Cephenemyia stimulator* larvae was found after necropsy



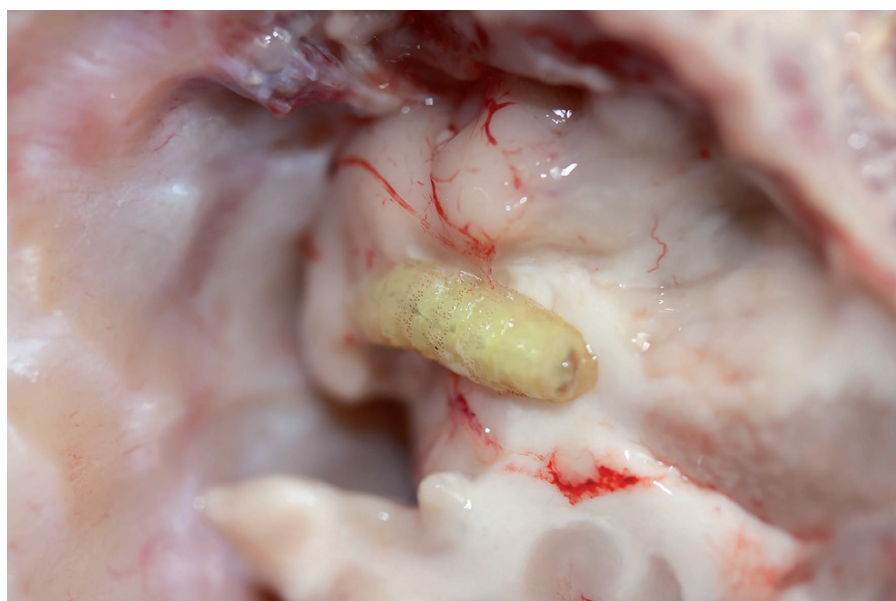

Figure 3. Location of a second-instar *Cephenemyia stimulator* larva in the host brain of the roe deer after necropsy. The parenchyma of the brain peripheral to the location of the larva appeared embedded in hemorrhagic fluid.

Acknowledgements

This study was funded by the Spanish Federation of Hunters (FEC), the Foundation for the Study and Defence of the Nature and Game (FEDENCA), and the National Federation of Hunters (France) (Project: FNC-PSN-PR5-2013). The research activities of NC-F, AS and JMP are partially supported by the Junta de Andalucía, Plan Andaluz de Investigación (BIO-220 and RNM-118 groups). The procedures used in this study were carried out in compliance with Spanish legislation on animal experimentation and welfare.

References

- Arias M.S., Pajares G., Díez-Baños N., Pérez-Creo A., Prieto A., Díez-Baños P. & Morrondo P. 2016. Cephemyiosis, an emergent myiasis in roe deer (*Capreolus capreolus*) from northwestern Spain. *Parasitology Research*, 115: 4605-4610. DOI: [10.1007/s00436-016-5251-7](https://doi.org/10.1007/s00436-016-5251-7)
- Arias M.S., Pajares G., Paz-Silva A., Díez-Baños N., Suárez J.L., Díez-Baños P., Sánchez-Andrade R. & Morrondo P. 2014. Antigen characterization from second instars of oestrid bot flies for the detection of anti-*Cephenemyia stimulator* antibodies by ELISA in roe deer (*Capreolus capreolus*). *Medical and Veterinary Entomology*, 28 Suppl. 1: 83-89. DOI: [10.1111/mve.12080](https://doi.org/10.1111/mve.12080)
- Bernard J. & Biesemans W. 1975. A propos des oestrides parasites du chevreuil en Belgique. *Bulletin Annuelle de la Société Royale Belge d'Entomologie*, 111: 71-95.
- Blickle R.L. 1956. Notes on the life history of *Cephenomyia phobifer* Clark (Diptera). *Entomological News*, 67: 13-14.
- Brooks J.W. 2016. Postmortem changes in animal carcasses and estimation of the postmortem interval. *Veterinary Pathology*, 53: 929-940. DOI: [10.1177/0300985816629720](https://doi.org/10.1177/0300985816629720)
- Calero-Bernal R. & Habela M.A. 2013. First report of *Cephenemyia stimulator* (Diptera, Oestridae) parasitizing roe deer (*Capreolus capreolus*) in Extremadura (Spain). *Galemys, Spanish Journal of Mammalogy*, 25: 29-34. DOI: [10.7325/Galemys.2013.A03](https://doi.org/10.7325/Galemys.2013.A03)
- Colwell D.D. 2006. Life cycle strategies. Pp. 67-77. In: D.D. Colwell, M.J.R. Hall & P.J. Scholl (eds). *The Oestrid Flies: Biology, Host-parasite Relationships, Impact and Management*. CABI Publishing, Wallingford.
- Colwell D.D., Hall M.J.R. & Scholl P.J. 2006. A synopsis of the biology, hosts, distribution, disease significance and management of the genera. Pp. 220-305. In: D.D. Colwell, M.J.R. Hall & P.J. Scholl (eds). *The Oestrid Flies: Biology, Host-parasite Relationships, Impact and Management*. CABI Publishing, Wallingford.
- Cook J.R. Jr., Levesque D.C. & Nuehring L.P. 1985. Intracranial cuterebral myiasis causing acute lateralizing meningoencephalitis in two cats. *Journal of the American Animal Hospital Association*, 21: 279-284.
- de la Fuente A.M. 2014. *Análisis morfológico y molecular de especies de la subfamilia Oestrinae (Diptera, Oestridae)*. Master Thesis, University of Jaén, Spain, 69 pp.
- Drozd J. 1961. Cephemyiinae (Diptera: Oestridae) of cervids in Poland. *Wiadomości Parazytologiczne*, 8: 381-382.
- Dudzinski W. 1970. Studies on *Cephenemyia stimulator* (Clark) (Diptera, Oestridae), the parasite of European roe deer, *Capreolus capreolus* (L.). I. Biology. *Acta Parasitologica Polonica*, 18: 555-572.
- Dunn L.H. 1934. Prevalence and importance of the tropical warble fly *Dermatobia hominis* Linn. in Panama. *Journal of Parasitology*, 20: 219-226.
- Fidalgo L.E., López-Beceiro A.M., Vila-Pastor M., Martínez-Carrasco C., Barreiro-Vázquez J.D. & Pérez J.M. 2015. Use of computed tomography as a non-invasive method for diagnosing cephenemyiosis in roe deer (*Capreolus capreolus*). *Medical and Veterinary Entomology*, 29: 110-113. DOI: [10.1111/mve.12087](https://doi.org/10.1111/mve.12087)
- Glass E.N., Cornetta A.M., de Lahunta A., Center S.A. & Kent M. 1998. Clinical and clinicopathologic features in 11 cats with *Cuterebra* larvae myiasis in the central nervous system. *Journal of Veterinary Internal Medicine*, 12: 365-368. DOI: [10.1111/j.1939-1676.1998.tb02136.x](https://doi.org/10.1111/j.1939-1676.1998.tb02136.x)
- Hadlow W.J., Ward J.K. & Krinsky W.L. 1977. Intracranial myiasis by *Hypoderma bovis* (Linnaeus) in a horse. *Cornell Veterinary*, 67: 272-281.
- Jögisalu I. 2010. *Roe deer nose botfly (Cephenemyia stimulator Clark, 1815) (Diptera: Oestridae) larvae and helminths impact on the European roe deer (Capreolus capreolus Linnaeus, 1758)*. Master Thesis. University of Tartu, Estonia, 48 pp.
- Kalelioglu M., Aktürk G., Aktürk F. et al. 1989. Intracerebral myiasis from *Hypoderma bovis* larva in a child. Case report. *Journal of Neurosurgery*, 71: 929-931. DOI: [10.3171/jns.1989.71.6.0929](https://doi.org/10.3171/jns.1989.71.6.0929)
- Király I. & Egri B. 2004. Naso-pharyngeal bot infestation of the roe deer population of Tolna county. *Magyar Allatorvosok Lapja*, 126: 433-438.
- Kutzer E. 2000. The treatment of oestrinosis and hypodermosis in red deer (*Cervus elaphus hippelaphus*) and roe deer (*Capreolus c. capreolus*) by means of ivermectin (Ivomec (R)). *Berliner und Münchener Tierärztliche Wochenschrift*, 113: 149-151.
- López-Beceiro A.M., Martínez-Carrasco C., Pérez J.M., Colins B. & Fidalgo, L.E. 2015. Prevalencia de *Cephenemyia stimulator* en Galicia. 33^èmes Rencontres du GEEFSM, Balme, Italy.

- Maes S. & Boulard C. 2001. Deer myiasis in France. Pp. 181-186. En: M. Good *et al.* (eds.). *Mange and myiasis of livestock*. COST Action 833.
- Nickel E.A., Danner G. & Stubbe I. 1986. Morphologische und metrische untersuchungen an larven I von *Cephenemyia stimulator* (Diptera, Oestridae). *Angewandte Parasitologie*, 27: 187-192.
- Nilssen A.C., Isomursu M. & Oksanen A. 2008. The moose throat bot fly *Cephenemyia ulrichii* larvae (Diptera: Oestridae) found developing in roe deer (*Capreolus capreolus*) for the first time. *Acta Veterinaria Scandinavica*, 50: 14. DOI: [10.1186/1751-0147-50-14](https://doi.org/10.1186/1751-0147-50-14)
- Notario A. & Castresana L. 2001. Contribution to the knowledge of *Cephenemyia stimulator* Clark, 1815 (Diptera, Oestridae) in Spain. *Folia Venatoria*, 30-31: 325-326.
- Olander H.J. 1967. The migration of *Hypoderma lineatum* in the brain of a horse. A case report and review. *Veterinary Pathology*, 4: 477-483.
- Rivosecchi L., Zanin E., Cavallini C. & De Paoli C. 1978. Infestation of roe deer by *Cephenemyia stimulator* (Clark) (Diptera, Oestridae) in Trent province. *Parassitologia*, 20: 143-152.
- Rossi M.A. & Zucoloto S. 1973. Fatal cerebral myiasis caused by the tropical warble fly, *Dermatobia hominis*. *American Journal of Tropical Medicine and Hygiene*, 22: 267-269. DOI: [10.4269/ajtmh.1973.22.267](https://doi.org/10.4269/ajtmh.1973.22.267)
- Salaba O., Vadlejch J., Petrtyl M., Valek P., Kudrnacova M., Jankovska I., Bartak M. *et al.* 2013. *Cephenemyia stimulator* and *Hypoderma diana* infection of roe deer in the Czech Republic over an 8-year period. *Parasitology Research*, 112: 1661-1666. DOI: [10.1007/s00436-013-3322-6](https://doi.org/10.1007/s00436-013-3322-6)
- Sartin E.A., Hendrix C.M., Dillehay D.L. & Nicholls B. 1986. Cerebral cuterebrosis in a dog. *Journal of the American Veterinary Medicine Association*, 189: 1338-1339.
- Stéen M., Faber W.E. & Oksanen A. 1998. Disease and genetical investigations of Fennoscandian Cervids - a review. *Alces*, 34: 287-310.
- Sugár L. 1974. The occurrence of nasal throat bot flies (Oestridae) in wild ruminants in Hungary. *Parasitologia Hungarica*, 7: 181-189.
- Truett G.E., Heeger P., Mynatt R.L., Truett A.A., Walker, J.A. & Warman M.L. 2000. Preparation of PCR-quality mouse genomic DNA with hot sodium hydroxide and tris (HotSHOT). *BioTechniques*, 29, 52-54. DOI: [10.2144/00291bm09](https://doi.org/10.2144/00291bm09)
- Ullrich H. 1938. Zur biologie der Rachenbremsen unseres einheimischer Wildes, Genus *Cephenomyia* Latreille und Genus *Pharyngomyia* Schiner. *Verhandlungen VII Kongress Entomologie*, III: 2149-2162.
- Zhang D.X. & Hewitt G.M. 1997. Assessment of the universality and utility of a set of conserved mitochondrial COI primers in insects. *Insect Molecular Biology*, 6: 143-150. DOI: [10.1111/j.1365-2583.1997.tb00082.x](https://doi.org/10.1111/j.1365-2583.1997.tb00082.x)
- Zumpt F. 1965. *Myiasis in man and animals in the Old World*. Butterworths, London. 267 pp.

Submitted: 5 November 2020

Accepted: 14 February 2021

Associate editor was Francisco Ruiz Fons